**CASE 1: FIBROMA** A 48-year-old female patient complained of growth on the left side of the cheek since 1.5 years.

# EXTRAORAL PHOTOGRAPH

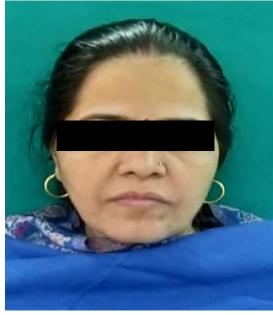

INTRAORAL PHOTOGRAPH

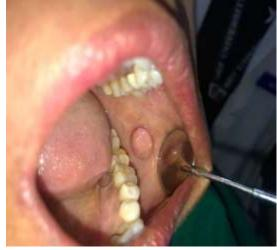

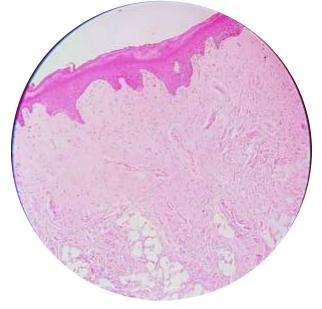

CASE 2: PYOGENIC GRANULOMA A 36-year-old female patient complained of occasional pain and swelling in the lower left back tooth region since 2.5 months.

## EXTRAORAL PHOTOGRAPH

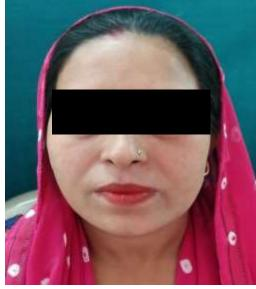

INTRAORAL PHOTOGRAPH

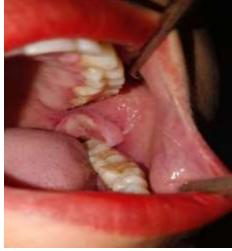

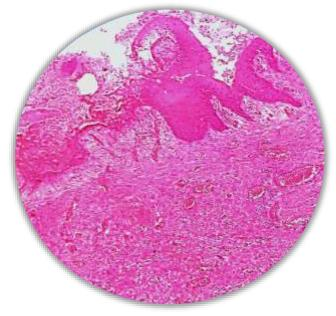

**CASE 3: ORAL TUBERCULOSIS** A 36-year-old female patient complained of pain and ulceration in the lower left back tooth region since 20 days.

## EXTRAORAL PHOTOGRAPH

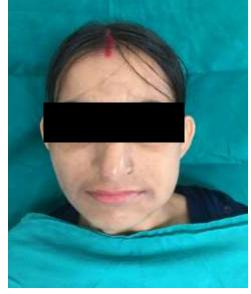

## **INTRAORAL PHOTOGRAPH**

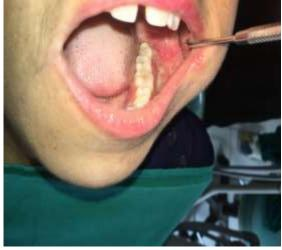

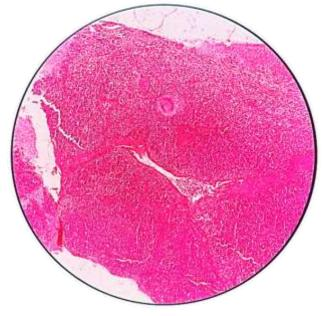

# **CASE 4: PERIPHERAL OSSIFYING FIBROMA**

A 29-year-old female patient complained of recurrence of soft tissue growth in the lower right front tooth region of the jaw, since 6 years. The patient had undergone surgical excision for similar growth in the same location 7 years back from a government hospital. The growth recurred after 3 months on the same site.

### INTRAORAL PHOTOGRAPH

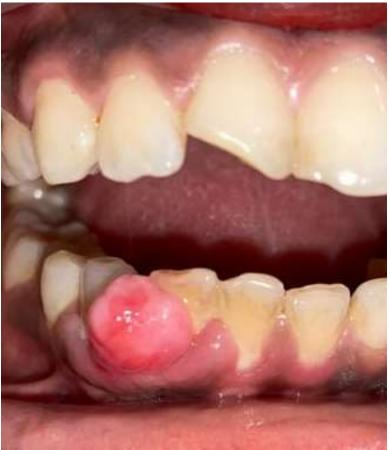

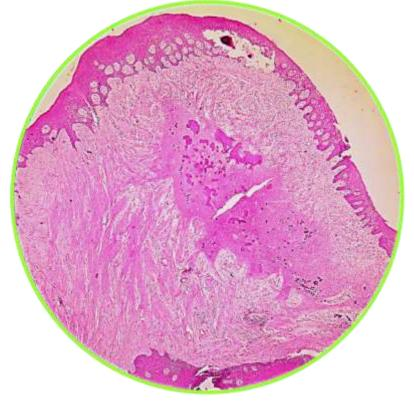

**CASE 5: VERRUCOUS HYPERPLASIA** A 56-year-old male patient complained of a white patch on the right side of the cheek since 2 years.

# EXTRAORAL PHOTOGRAPH

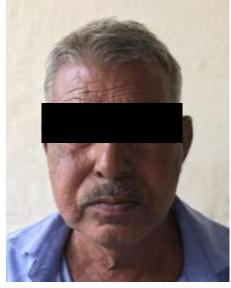

INTRAORAL PHOTOGRAPH

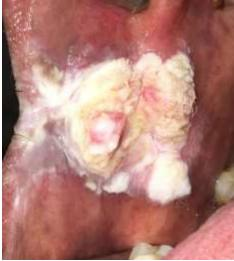

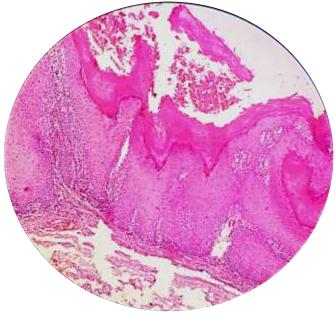

**CASE 6 : MUCOCELE** A 24-year-old female patient complained of swelling with pus discharge on right side of the lower lip, since 1 month.

## EXTRAORAL PHOTOGRAPH

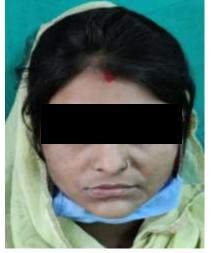

## INTRAORAL PHOTOGRAPH

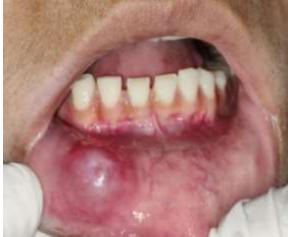

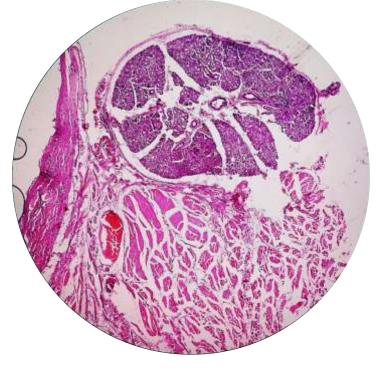

**CASE 7: WELL-DIFFERENTIATED SQUAMOUS CELL CARCINOMA** A 74-year-old male patient complained of soft tissue growth on the right side of the cheeks since 1 year. he also complained of a burning sensation while having hot/ cold/ salty/ spicy food.

### **INTRAORAL PHOTOGRAPH**

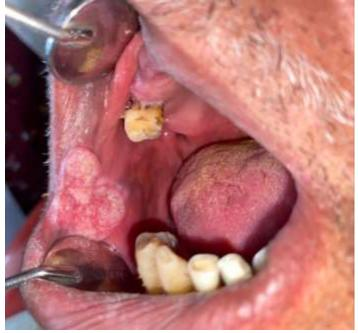

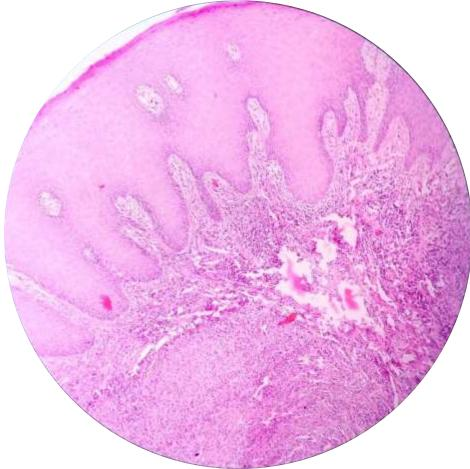

# **CASE 8: ASPERGILLOSIS**

A 50-year-old female patient complained of pain and swelling in the upper left back tooth region since 3 months, and nasal congestion since 2 months. She gave a history of extraction of 26 under local anesthesia, 3-months ago. After a few days of extraction, the patient experienced severe pain at the extraction site.

### EXTRAORAL PHOTOGRAPH

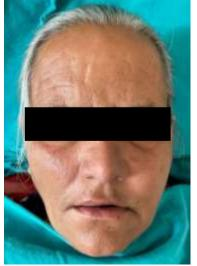

#### **INTRAORAL PHOTOGRAPH**

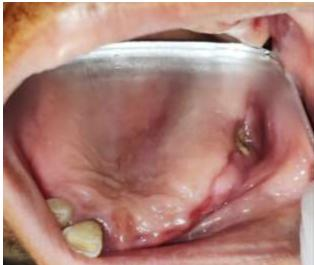

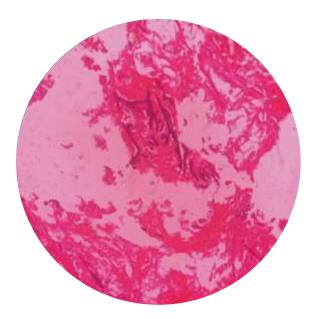

**CASE 9: FIBROLIPOMA** A 48-year-old female patient complained of pain and of growth in the lower right back tooth region since 1 month.

# INTRAORAL PHOTOGRAPH



